



Multicentric Osteolysis Nodulosis and Arthropathy

Synonyms: Torg Syndrome, Torg-Winchester Syndrome, *MMP2*-Related Multicentric Osteolysis, Nodulosis, and Arthropathy

Gandham SriLakshmi Bhavani, MSc, PhD,¹ Hitesh Shah, MS,² Anju Shukla, MD, DM,¹ and Katta Mohan Girisha, MD, DM¹

Created: July 14, 2016; Revised: March 30, 2023.

Summary

Clinical characteristics

Multicentric osteolysis nodulosis and arthropathy (MONA) is a skeletal dysplasia characterized by progressive osteolysis (particularly of the carpal and tarsal bones), osteoporosis, subcutaneous nodules on the palms and soles, and progressive arthropathy (joint contractures, pain, swelling, and stiffness). Other manifestations include coarse facies, pigmented skin lesions, cardiac defects, and corneal opacities. Onset is usually between ages six months and six years (range: birth to 11 years).

Diagnosis/testing

The diagnosis of MONA is established in a proband with characteristic clinical and radiographic findings and either biallelic pathogenic variants in *MMP2* or decreased activity of the enzyme matrix metalloproteinase 2.

Management

Treatment of manifestations: Treatment is supportive only and can include physical therapy (which may slow the rate of development of contractures and prolong mobility) and mobility aids. Pain medications may not provide relief unless the pain is due to secondary osteoarthritis/contractures. Daily recommended supplementation of vitamin D and calcium; standard management of congenital heart defects; management of scoliosis and kyphosis per orthopedist.

Surveillance: Annual joint assessment by a rheumatologist or orthopedic surgeon. Evaluation with cardiologist as needed for follow up of congenital heart disease. Annual assessment for scoliosis and kyphosis.

Agents/circumstances to avoid: Physical trauma to reduce the risk of fractures.

Author Affiliations: 1 Department of Medical Genetics, Kasturba Medical College of Manipal, Manipal Academy of Higher Education, Manipal, India; Email: gsl.bhavani@manipal.edu; Email: anju.shukla@manipal.edu; Email: girish.katta@manipal.edu. 2 Pediatric Orthopedics Services, Department of Orthopedics, Kasturba Medical College of Manipal, Manipal Academy of Higher Education, Manipal, India; Email: hiteshshah12@gmail.com.

Genetic counseling

MONA is inherited in an autosomal recessive manner. At conception, each sib of an affected individual has a 25% chance of being affected, a 50% chance of being an asymptomatic carrier, and a 25% chance of being unaffected and not a carrier. Once the *MMP2* pathogenic variants have been identified in an affected family member, carrier testing for at-risk relatives and prenatal and preimplantation genetic testing for a pregnancy at increased risk are possible.

Diagnosis

Formal diagnostic criteria have not been established for multicentric osteolysis nodulosis and arthropathy (MONA).

Suggestive Findings

MONA **should be suspected** in individuals with the following clinical findings, radiographic findings, and family history.

Clinical findings

- Joint disease manifest predominantly as pain, swelling, and contractures of the small joints of the hands and feet in early childhood (See Figure 1 and Figure 2.)
- Subcutaneous nodules, usually on the palms and soles (See Figure 2.)
- Coarse facial features
- Gingival hypertrophy

Radiographic findings

- Progressive osteopenia and osteolysis with early and predominant involvement of the bones of the hands (see Figure 4) and feet (see Figure 5). The carpal and tarsal bones, which are initially well formed, slowly show thinning of the cortices, osteopenia, and finally osteolysis, becoming small and irregular or disappearing completely.
- Thin cortices of the long bones (see Figure 6). The metacarpals, metatarsals, and phalanges are most affected.
- Milder and similar changes in other bones

Family history is consistent with autosomal recessive inheritance (e.g., affected sibs and/or parental consanguinity). Absence of a known family history does not preclude the diagnosis

Establishing the Diagnosis

The diagnosis of MONA **is established** in a proband with characteristic clinical and radiographic findings by identification of biallelic pathogenic (or likely pathogenic) variants in *MMP2* on molecular genetic testing (see Table 1) or decreased activity of the enzyme matrix metalloproteinase 2 by gelatin zymography.

Note: (1) Per ACMG/AMP variant interpretation guidelines, the terms "pathogenic variants" and "likely pathogenic variants" are synonymous in a clinical setting, meaning that both are considered diagnostic and both can be used for clinical decision making [Richards et al 2015]. Reference to "pathogenic variants" in this section is understood to include any likely pathogenic variants. (2) Identification of biallelic *MMP2* variants of uncertain significance (or of one known *MMP2* pathogenic variant and one *MMP2* variant of uncertain significance) does not establish or rule out the diagnosis.



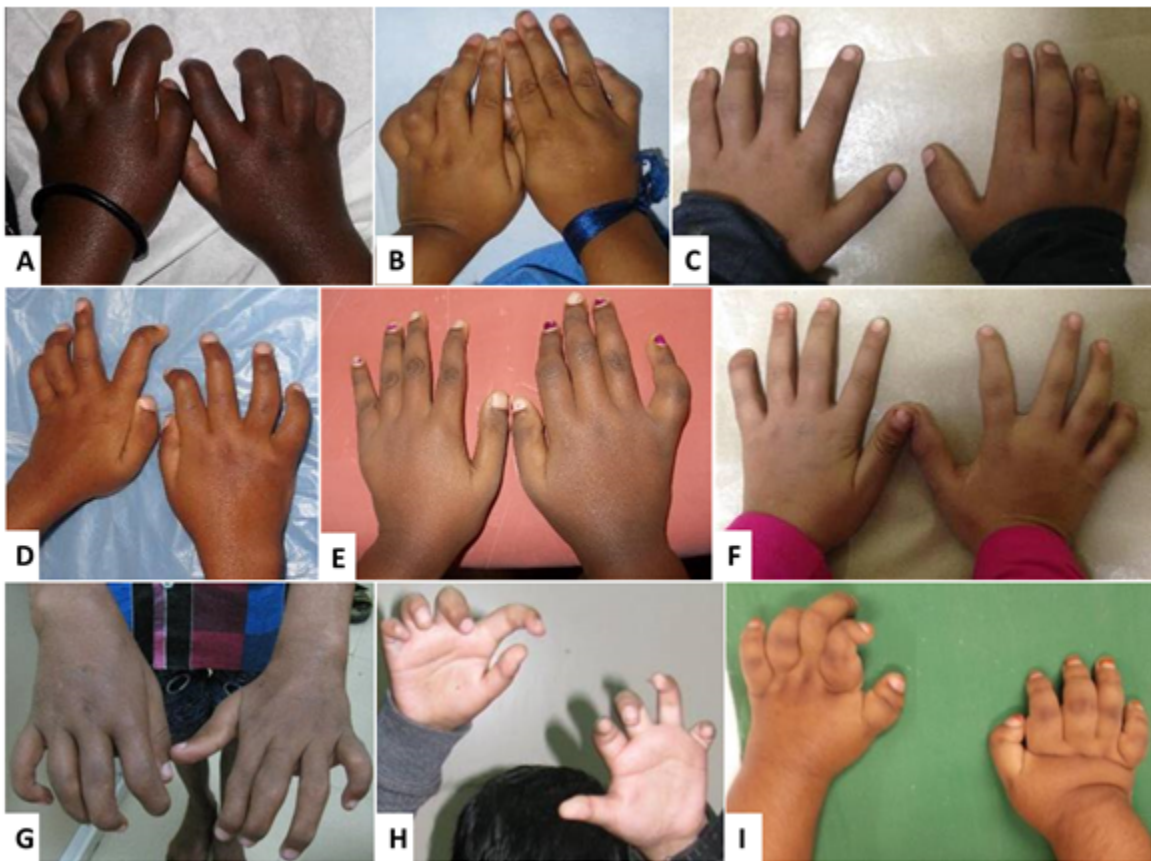

Figure 1. Hands of different children with MONA showing joint contractures and swelling of the digits at age 4 years (A), 5 years (B), 7 years (C,D), 9 years (E), 10 years (F), 13 years (G,H), and 15 years (I).

From Bhavani et al [2016]; republished with permission of John Wiley and Sons

Molecular Genetic Testing

Testing approaches can include a combination of **gene-targeted testing** (single-gene testing, multigene panel) and **comprehensive genomic testing** (exome sequencing, genome sequencing) depending on the phenotype.

Gene-targeted testing requires that the clinician determine which gene(s) are likely involved, whereas genomic testing does not. Individuals with the distinctive findings described in Suggestive Findings are likely to be diagnosed using gene-targeted testing (see **Option 1**), whereas those in whom the diagnosis of MONA has not been considered are more likely to be diagnosed using genomic testing (see **Option 2**).

Option 1

- **Single-gene testing.** Sequence analysis of *MMP2* is performed first to detect small intragenic deletions/insertions and missense, nonsense, and splice site variants. Note: Depending on the sequencing method used, single-exon, multiexon, or whole-gene deletions/duplications may not be detected. If only one or no variant is detected by the sequencing method used, the next step is to perform gene-targeted deletion/duplication analysis to detect exon and whole-gene deletions or duplications.
- **A multigene panel** that includes *MMP2* and other genes of interest (see Differential Diagnosis) may also be considered. Note: (1) The genes included in the panel and the diagnostic sensitivity of the testing used for each gene vary by laboratory and are likely to change over time. (2) Some multigene panels may include genes not associated with the condition discussed in this *GeneReview*; thus, clinicians need to



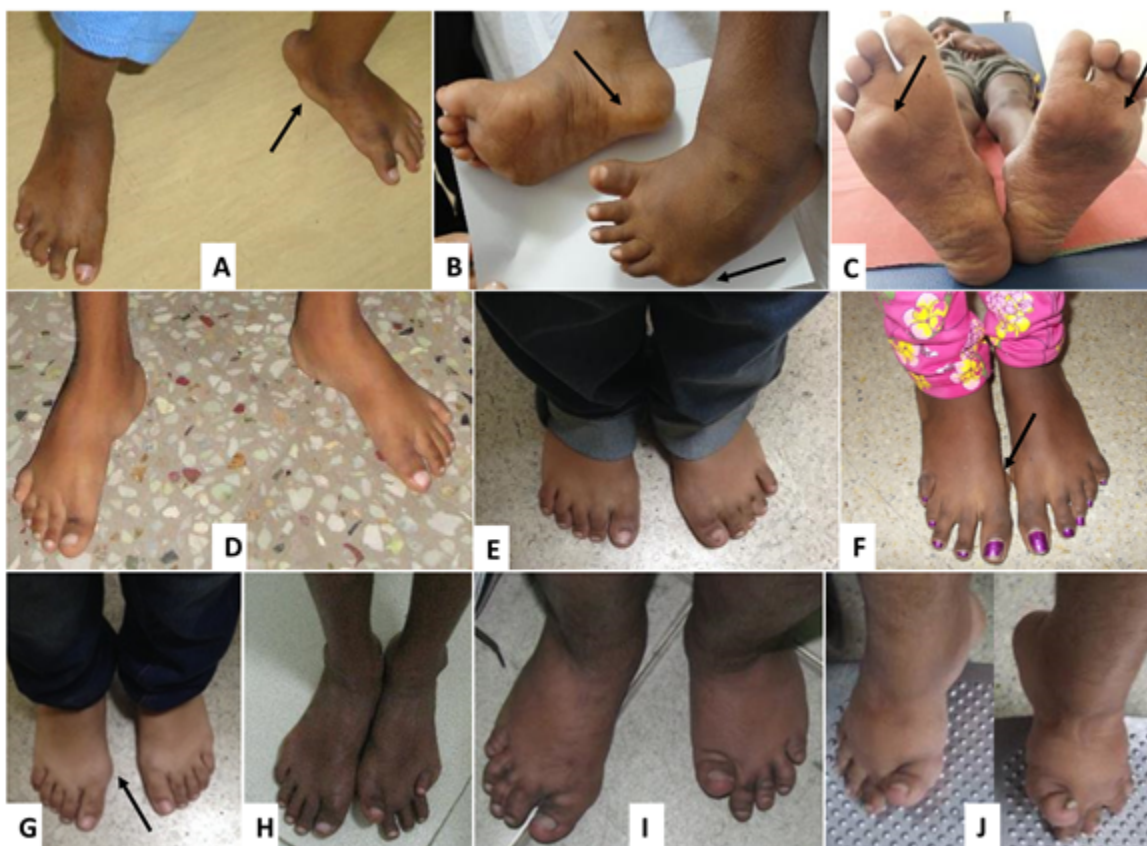

Figure 2. Feet of different individuals with MONA at ages 5 years (A), 6 years (B,C), 7 years (D,E), 9 years (F), 10 years (G), 13 years (H,I), and 15 years (J). Subcutaneous nodules are seen in A, B, C, F, G (arrows).

From Bhavani et al [2016]; republished with permission of John Wiley and Sons

determine which multigene panel is most likely to identify the genetic cause of the condition while limiting identification of variants of uncertain significance and pathogenic variants in genes that do not explain the underlying phenotype. (3) In some laboratories, panel options may include a custom laboratory-designed panel and/or custom phenotype-focused exome analysis that includes genes specified by the clinician. (4) Methods used in a panel may include sequence analysis, deletion/duplication analysis, and/or other non-sequencing-based tests.

For an introduction to multigene panels click [here](#). More detailed information for clinicians ordering genetic tests can be found [here](#).

Option 2. Comprehensive genomic testing does not require the clinician to determine which gene is likely involved. **Exome sequencing** is most commonly used; **genome sequencing** is also possible.

For an introduction to comprehensive genomic testing click [here](#). More detailed information for clinicians ordering genomic testing can be found [here](#).

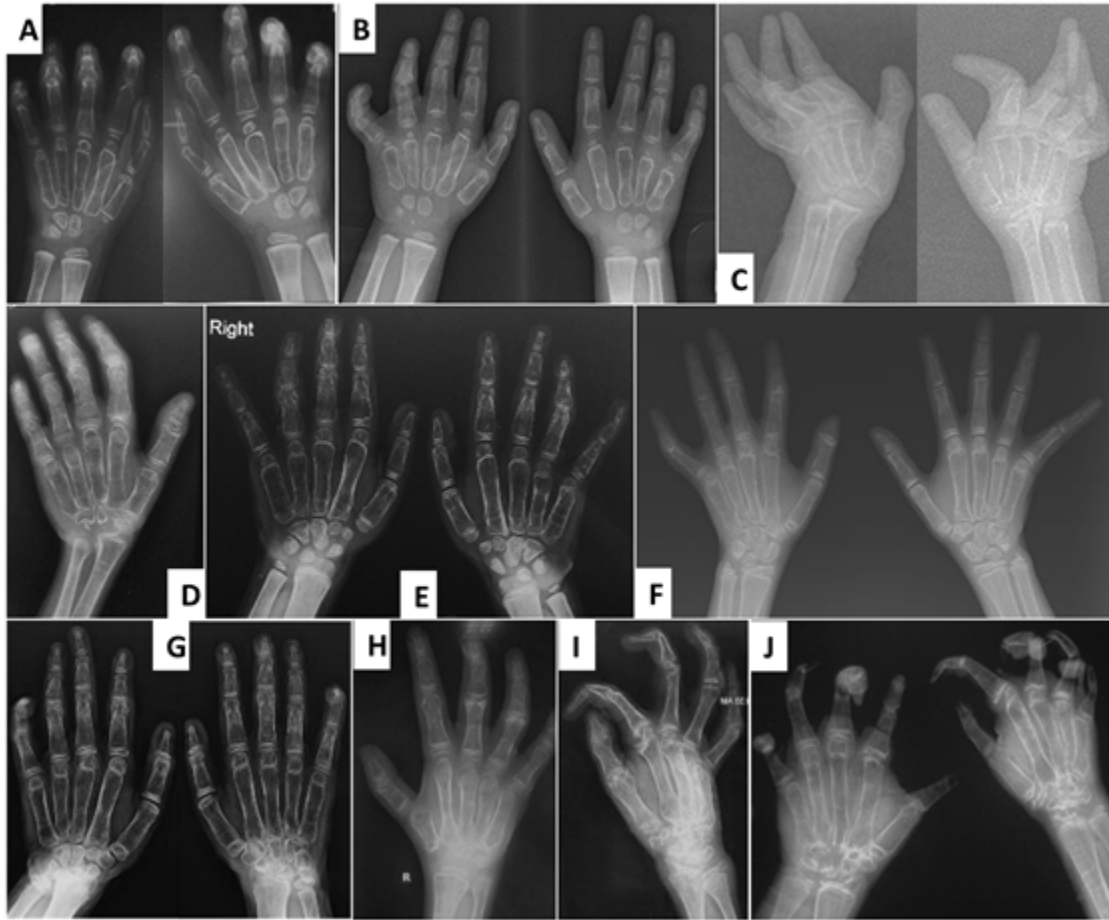

Figure 4. Radiographs of the hands of different children with MONA at age 4 years (A), 5 years (B), 6 years (C,D), 7 years (E), 9 years (F), 10 years (G), 11 years (H), and 13 years (I,J). All have diffuse osteopenia and cortical thinning, most striking in the metacarpals. In (C), (D), and (G-J), carpal bones are small, irregular, and poorly ossified, consistent with osteolysis, with varying degrees of collapse of the carpal rows. Contractures are seen most prominently in (C), (I), and (J).

From Bhavani et al [2016]; republished with permission of John Wiley and Sons



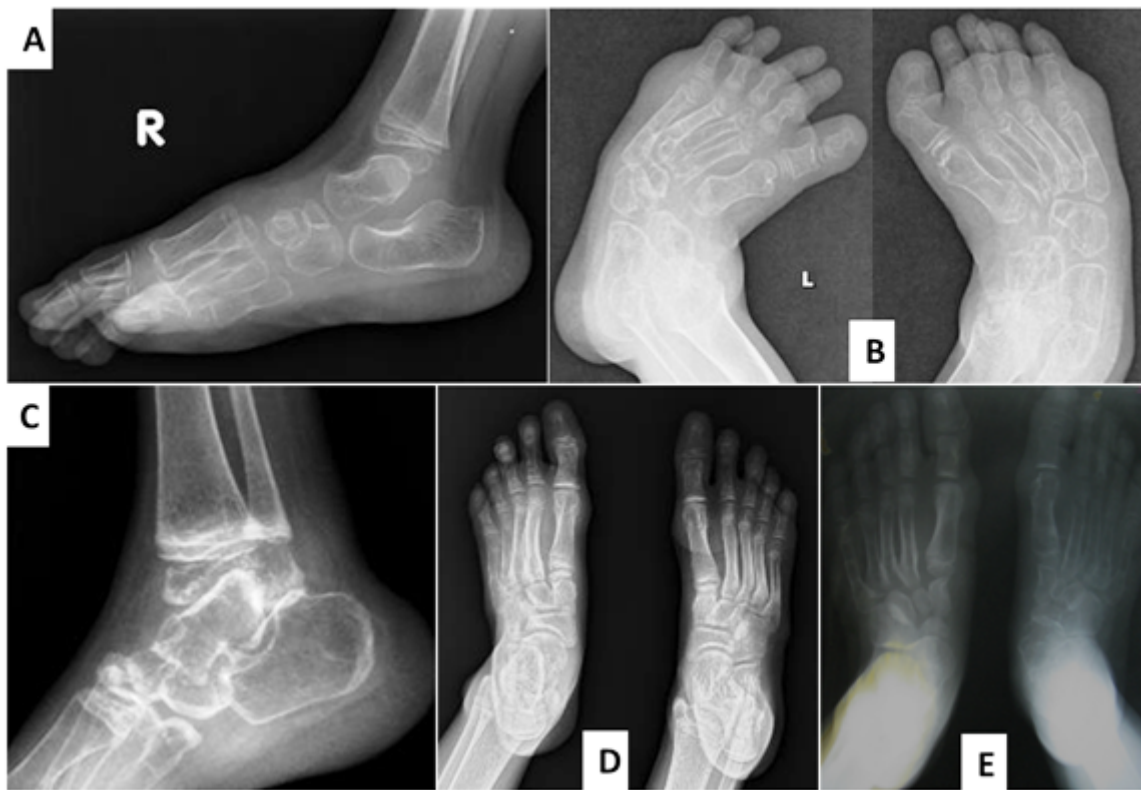

Figure 5. Radiographs of the feet of affected individuals at ages 5 years (A), 6 years (B), 7 years (C), 9 years (D), and 13 years (E). All cases demonstrate diffuse osteopenia. Small tarsal bones for age with irregular margins, particularly in (C) and (E), are reflective of osteolysis.

From Bhavani et al [2016]; republished with permission of John Wiley and Sons



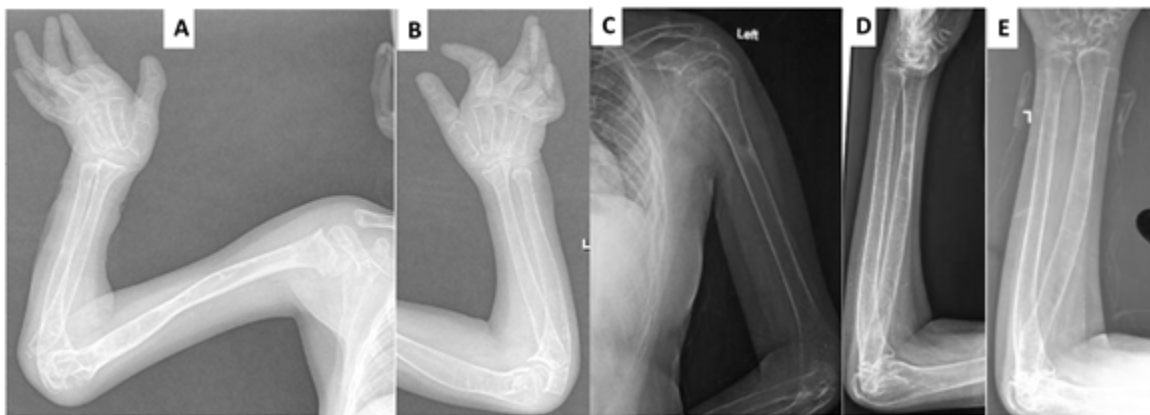

Figure 6. Radiographs of the long bones of the upper extremities in affected individuals at ages 6 years (A, B) and 13 years (C, D, E). All cases demonstrate decreased bone mineralization with cortical thinning.

From Bhavani et al [2016]; republished with permission of John Wiley and Sons

Table 1. Molecular Genetic Testing Used in Multicentric Osteolysis Nodulosis and Arthropathy

Gene ¹	Method	Proportion of Pathogenic Variants ² Detectable by Method
<i>MMP2</i>	Sequence analysis ³	>98% ⁴
	Gene-targeted deletion/duplication analysis ⁵	None reported ⁴

1. See Table A. Genes and Databases for chromosome locus and protein.

2. See Molecular Genetics for information on variants detected in this gene.

3. Sequence analysis detects variants that are benign, likely benign, of uncertain significance, likely pathogenic, or pathogenic. Variants may include small intragenic deletions/insertions and missense, nonsense, and splice site variants; typically, exon or whole-gene deletions/duplications are not detected. For issues to consider in interpretation of sequence analysis results, click [here](#).

4. Martignetti et al [2001], Zankl et al [2005], Rouzier et al [2006], Phadke et al [2007], Zankl et al [2007], Tuysuz et al [2009], Gok et al [2010], Jeong et al [2010], Temtamy et al [2012], Castberg et al [2013], Azzollini et al [2014], Ekbote et al [2014], Bader-Meunier et al [2016], Bhavani et al [2016], Pichler et al 2016, Kröger et al [2019], Elsebaie et al [2021] and data derived from the subscription-based professional view of Human Gene Mutation Database [Stenson et al 2020]

5. Gene-targeted deletion/duplication analysis detects intragenic deletions or duplications. Methods used may include a range of techniques such as quantitative PCR, long-range PCR, multiplex ligation-dependent probe amplification (MLPA), and a gene-targeted microarray designed to detect single-exon deletions or duplications.

Analysis of Enzyme Activity

Analysis of matrix metalloproteinase 2 enzyme activity can be performed by the electrophoretic technique gelatin zymography on body fluids and/or cell or tissue extracts [Martignetti et al 2001, Azzollini et al 2014]. In contrast to controls, affected individuals show complete loss of enzyme activity.

Clinical Characteristics

Clinical Description

Multicentric osteolysis nodulosis and arthropathy (MONA) is a skeletal dysplasia characterized by progressive osteolysis (particularly of the carpal and tarsal bones), osteoporosis, subcutaneous nodules on the palms and soles, and progressive arthropathy (contractures, pain, joint swelling/stiffness). Other manifestations include pigmented lesions on the skin, coarse facies, corneal opacities, and cardiac defects.

Most affected children are apparently normal at birth. Onset is usually between ages six months and six years [Azzollini et al 2014]; the range is from birth to 11 years [Castberg et al 2013, Bhavani et al 2016].

To date, 51 individuals have been identified with biallelic pathogenic variants in *MMP2* [Martignetti et al 2001, Zankl et al 2005, Rouzier et al 2006, Phadke et al 2007, Zankl et al 2007, Tuysuz et al 2009, Gok et al 2010, Jeong et al 2010, Temtamy et al 2012, Castberg et al 2013, Azzollini et al 2014, Ekbote et al 2014, Bader-Meunier et al 2016, Bhavani et al 2016, Pichler et al 2016, Kröger et al 2019, Elsebaie et al 2021]. The following description of the phenotypic features associated with this condition is based on these reports.

Table 2. Multicentric Osteolysis Nodulosis and Arthropathy: Frequency of Select Features

Feature	% of Persons w/Feature	Comment
Joint disease	~100%	
Progressive osteolysis	100%	Onset in the first few years of life
Osteopenia	100%	
Coarse facial features	~86%	
Gingival hypertrophy	~35%	

Table 2. continued from previous page.

Feature	% of Persons w/Feature	Comment
Subcutaneous nodules	~80%	
Congenital heart disease	>30%	

Joint manifestations. Peripheral joints are more involved than proximal joints. Small joints of the hands and feet are the most obvious sites of involvement. Progressive bone destruction leads to pain, swelling, stiffness, and later flexion contractures (Figure 1, Figure 2). Foot and hand deformities and progressive shortening of digits occur with age.

Knees show swelling and contractures in the majority (Figure 3); hip involvement is less severe [Bhavani et al 2016].

Wrists, ankles, and elbows are also involved.

Over time all affected individuals need assistance with mobility. Those with more severe manifestations are wheelchair bound between ages three and 12 years [Zankl et al 2005, Rouzier et al 2006, Temtamy et al 2012].

Osteopenia. Low bone density and osteoporosis may lead to an increased risk of fracture of long bones and vertebrae [Jeong et al 2010, Temtamy et al 2012].

Short stature. Most individuals have short stature [Castberg et al 2013]. Stature is normal in early childhood; progressive bone and joint deformities could be the cause of short stature.

Facial features. Coarsening of facial features, bulbous nose, proptosis, strabismus, and gingival hypertrophy have been observed in several affected individuals [Bhavani et al 2016].

Skin. Subcutaneous, firm, palpable nodules in the palms and soles are noted in the majority of (but not all) affected individuals (Figures 2B and 2C). The presence of subcutaneous nodules may be age dependent. To date it has not been possible to determine if these nodules are painful as affected individuals have pain in their hands and feet due to osteopenia, fractures, contractures, limitation of movement, and sometimes inflammation.

Other cutaneous manifestations include hyperpigmentation and thickening. Serpiginous hyperpigmented cutaneous lesions are present in a few individuals (Figures 3C and 3D) [Zankl et al 2005, Azzollini et al 2014, Bhavani et al 2016].

In some individuals excessive skin folds in the hands and feet have resulted from destruction of underlying bones (Figure 1I).

Heart. Congenital heart defects (transposition of great arteries, atrial septal defect, ventricular septal defect, bicuspid aortic valve, and mitral valve prolapse) have been observed in one third of individuals reported to date [Tuysuz et al 2009, Castberg et al 2013, Bhavani et al 2016].

Intellect is normal.

Other

- Scoliosis and kyphosis are observed in some individuals [Temtamy et al 2012, Azzollini et al 2014, Bhavani et al 2016, Kröger et al 2019].
- Corneal opacities are occasionally observed; however, vision is preserved.

Genotype-Phenotype Correlations

No genotype-phenotype correlations have been observed.



Figure 3. Swollen knee joints in children with MONA at age 6 years (A), 7 years (B), and 13 years (C,D). Note serpiginous hyperpigmented skin lesions in C and D.

From Bhavani et al [2016]; republished with permission of John Wiley and Sons

Nomenclature

In addition to MONA, this phenotype has been reported in the literature as Torg syndrome, Winchester-Torg (or Torg-Winchester) syndrome, and nodulosis-arthropathy-osteolysis (NAO) syndrome. All of these conditions have been shown to be caused by biallelic pathogenic variants in *MMP2* with no discernible genotype-phenotype correlation. The term MONA is therefore used throughout this *GeneReview* to refer to all of these conditions.

In the 2023 revision of the Nosology of Genetic Skeletal Disorders [Unger et al 2023], MONA is referred to as *MMP2*-related multicentric osteolysis, nodulosis, and arthropathy and is included in the osteolysis group.

Prevalence

The prevalence for this rare skeletal dysplasia is not available at present. To date 51 individuals (from 31 families) with molecularly proven MONA have been reported.

Genetically Related (Allelic) Disorders

No phenotypes other than those discussed in this *GeneReview* are known to be associated with germline pathogenic variants in *MMP2*.

Sporadic tumors (including gastric, colorectal, ovarian, melanoma, breast, and lung cancers) occurring as single tumors in the absence of any other findings of multicentric osteolysis nodulosis and arthropathy frequently harbor a somatic variant in *MMP2* that is **not** present in the germline. In these circumstances predisposition to these tumors is not heritable. For more information, see Cancer and Benign Tumors.

Differential Diagnosis

Table 3. Disorders to Consider in the Differential Diagnosis of Multicentric Osteolysis Nodulosis and Arthropathy (MONA)

Gene	DiffDx Disorder	MOI	Features Overlapping w/MONA	Features Distinguishing from MONA
<i>ANTXR2</i>	Hyaline fibromatosis syndrome (HFS)	AR	Skin thickening; coarse facies; osteopenia & osteolysis; similar early manifestations in some affected persons	In HFS: hyaline deposits in papillary dermis & other tissues, pearly papules of face & neck, perianal masses, differing pattern of bone involvement
<i>LAC1</i>	Juvenile arthritis (JUVAR) (OMIM 618795)	AR	Onset in childhood, joint deformities, joint contractures, joint pain, joint swelling	In JUVAR: erosive arthritis, ↑ markers of inflammation; fever &/or erythematous rash in some persons In MONA: subcutaneous nodules, gingival hypertrophy

Table 3. continued from previous page.

Gene	DiffDx Disorder	MOI	Features Overlapping w/MONA	Features Distinguishing from MONA
<i>MAFB</i>	Multicentric carpal tarsal osteolysis ± nephropathy (MCTO) (OMIM 166300)	AD	Osteolysis of carpal & tarsal bones; joint swelling; onset in infancy	In MCTO: nephropathy (not always present); phalanges less affected
<i>MMP14</i> ¹	Winchester syndrome (OMIM 277950)	AR	Similar phenotype	None
<i>SH3PXD2B</i>	Frank-ter Haar syndrome (FTHS) (OMIM 249420)	AR	Osteolysis, craniofacial anomalies, contractures	IN FTHS: prominent anterior fontanel, bowing of long bones, kyphoscoliosis commonly observed In MONA: joint deformities noted in all affected persons; cognition normal
<i>TNFRSF11A</i>	Familial expansile osteolysis (FEO) (OMIM 174810)	AD	Osteolysis	In FEO: hearing loss, early loss of dentition, bowing of long bones, ↑ serum alkaline phosphatase & urinary hydroxyproline, differing radiographic appearance

AD = autosomal dominant; AR = autosomal recessive; DiffDx = differential diagnosis; MOI = mode of inheritance

1. Two families have been reported to date [Evans et al 2012, de Vos et al 2019].

Juvenile idiopathic arthritis. Like MONA, juvenile idiopathic arthritis is characterized by joint pain, swelling, and stiffness. Features distinguishing this condition from MONA include joint inflammation (tenderness and warmth), increased erythrocyte sedimentation rate, and C-reactive protein (minimal in some instances).

Bacterial infections and tubercular osteomyelitis may show some resemblance clinically and radiologically.

Management

Evaluations Following Initial Diagnosis

To establish the extent of disease and needs in an individual diagnosed with multicentric osteolysis nodulosis and arthropathy (MONA), the evaluations summarized in Table 4 (if not performed as part of the evaluation that led to the diagnosis) are recommended.

Table 4. Recommended Evaluations Following Initial Diagnosis in Individuals with Multicentric Osteolysis Nodulosis and Arthropathy

System/Concern	Evaluation	Comment
Musculoskeletal	<ul style="list-style-type: none"> Complete skeletal survey Eval by orthopedic surgeon, rheumatologist, & PT to assess joint range of motion 	
Cardiac	Cardiac eval incl echocardiogram	
Ophthalmologic	Eye exam	
Genetic counseling	By genetics professionals ¹	To inform affected persons & families re nature, MOI, & implications of MONA to facilitate medical & personal decision making

Table 4. continued from previous page.

System/Concern	Evaluation	Comment
Family support & resources	Assess need for: <ul style="list-style-type: none"> Community or online resources such as Parent to Parent; Social work involvement for parental support; Home nursing referral. 	

MOI = mode of inheritance; PT = physical therapist

I. Medical geneticist, certified genetic counselor, certified advanced genetic nurse

Treatment of Manifestations

Treatment is supportive.

Table 5. Treatment of Manifestations in Individuals with Multicentric Osteolysis Nodulosis and Arthropathy

Manifestation/Concern	Treatment	Comments
Joint manifestations	<ul style="list-style-type: none"> PT may slow rate of development of contractures & prolong mobility. Aids to ensure mobility (wheelchair & walking aids) may be needed as disease progresses. NSAIDs may not provide sufficient relief. Bisphosphonate therapy may or may not be helpful in controlling skeletal pain [Phadke et al 2007, Pichler et al 2016]. Referral to rheumatologist or pain clinic may be beneficial to develop an individual pain mgmt plan. 	Surgical release of contractures may not help [Author, personal observation].
Osteopenia/Osteolysis	<ul style="list-style-type: none"> At present no specific therapy can alleviate the progressive osteopenia. Assure that daily requirements of vitamin D & calcium are met. 	<ul style="list-style-type: none"> Pamidronate is probably not effective [Phadke et al 2007]. Steroids & immunosuppressants have been used w/o much benefit & are best avoided given the side effects [Al-Mayouf et al 2000, Zankl et al 2007, Tuysuz et al 2009, Castberg et al 2013, Ekbote et al 2014].
Congenital heart defects	Medical or surgical interventions as recommended by cardiologist	
Scoliosis/Kyphosis	Mgmt per orthopedist	

NSAID = nonsteroidal anti-inflammatory drug; PT = physical therapy

Surveillance

Table 6. Recommended Surveillance for Individuals with Multicentric Osteolysis Nodulosis and Arthropathy

System/Concern	Evaluation	Frequency
Joint manifestations	Assessment of joints by rheumatologist or orthopedic surgeon	Annually
Congenital heart defects	Eval by cardiologist	As recommended by cardiologist
Scoliosis/Kyphosis	Back exam	Annually

Agents/Circumstances to Avoid

Avoid physical trauma to reduce the risk of fractures.

Evaluation of Relatives at Risk

See Genetic Counseling for issues related to testing of at-risk relatives for genetic counseling purposes.

Pregnancy Management

No information on pregnancy management and outcomes is available.

Therapies Under Investigation

Search [ClinicalTrials.gov](https://clinicaltrials.gov) in the US and [EU Clinical Trials Register](https://clinicaltrialsregister.eu) in Europe for access to information on clinical studies for a wide range of diseases and conditions. Note: There may not be clinical trials for this disorder.

Genetic Counseling

Genetic counseling is the process of providing individuals and families with information on the nature, mode(s) of inheritance, and implications of genetic disorders to help them make informed medical and personal decisions. The following section deals with genetic risk assessment and the use of family history and genetic testing to clarify genetic status for family members; it is not meant to address all personal, cultural, or ethical issues that may arise or to substitute for consultation with a genetics professional. —ED.

Mode of Inheritance

Multicentric osteolysis nodulosis and arthropathy (MONA) is inherited in an autosomal recessive manner.

Risk to Family Members

Parents of a proband

- The parents of an affected child are obligate heterozygotes (i.e., presumed to be carriers of one *MMP2* pathogenic variant based on family history).
- Molecular genetic testing is recommended for the parents of a proband to confirm that both parents are heterozygous for an *MMP2* pathogenic variant and to allow reliable recurrence risk assessment. If a pathogenic variant is detected in only one parent and parental identity testing has confirmed biological maternity and paternity, the following possibilities should be considered:
 - One of the pathogenic variants identified in the proband occurred as a *de novo* event in the proband or as a postzygotic *de novo* event in a mosaic parent [Jónsson et al 2017].
 - Uniparental isodisomy for the parental chromosome with the pathogenic variant resulted in homozygosity for the pathogenic variant in the proband.
- Heterozygotes (carriers) are asymptomatic and are not at risk of developing the disorder.

Sibs of a proband

- If both parents are known to be heterozygous for an *MMP2* pathogenic variant, each sib of an affected individual has at conception a 25% chance of being affected, a 50% chance of being an asymptomatic carrier, and a 25% chance of being unaffected and not a carrier.
- The age of onset and manifestations may vary in sibs with the same biallelic *MMP2* pathogenic variants [Kröger et al 2019].

- Heterozygotes (carriers) are asymptomatic and are not at risk of developing the disorder.

Offspring of a proband. The offspring of an individual with MONA are obligate heterozygotes (carriers) for an *MMP2* pathogenic variant.

Other family members. Each sib of the proband's parents is at a 50% risk of being a carrier of an *MMP2* pathogenic variant.

Carrier Detection

Carrier testing for at-risk relatives requires prior identification of the *MMP2* pathogenic variants in the family.

Related Genetic Counseling Issues

Family planning

- The optimal time for determination of genetic risk and discussion of the availability of prenatal/preimplantation genetic testing is before pregnancy.
- It is appropriate to offer genetic counseling (including discussion of potential risks to offspring and reproductive options) to young adults who are affected, are carriers, or are at risk of being carriers.

DNA banking. Because it is likely that testing methodology and our understanding of genes, pathogenic mechanisms, and diseases will improve in the future, consideration should be given to banking DNA from probands in whom a molecular diagnosis has not been confirmed (i.e., the causative pathogenic mechanism is unknown). For more information, see Huang et al [2022].

Prenatal Testing and Preimplantation Genetic Testing

Once the *MMP2* pathogenic variants have been identified in an affected family member, prenatal and preimplantation genetic testing are possible.

Differences in perspective may exist among medical professionals and within families regarding the use of prenatal testing. While most centers would consider use of prenatal testing to be a personal decision, discussion of these issues may be helpful.

Resources

GeneReviews staff has selected the following disease-specific and/or umbrella support organizations and/or registries for the benefit of individuals with this disorder and their families. GeneReviews is not responsible for the information provided by other organizations. For information on selection criteria, click [here](#).

- **MedlinePlus**
Multicentric osteolysis, nodulosis, and arthropathy

Molecular Genetics

Information in the Molecular Genetics and OMIM tables may differ from that elsewhere in the GeneReview: tables may contain more recent information. —ED.

Table A. Multicentric Osteolysis Nodulosis and Arthropathy: Genes and Databases

Gene	Chromosome Locus	Protein	Locus-Specific Databases	HGMD	ClinVar

Table A. continued from previous page.

MMP2	16q12.2	72 kDa type IV collagenase	MMP2 database	MMP2	MMP2
----------------------	---------	----------------------------	-------------------------------	----------------------	----------------------

Data are compiled from the following standard references: gene from [HGNC](#); chromosome locus from [OMIM](#); protein from [UniProt](#). For a description of databases (Locus Specific, HGMD, ClinVar) to which links are provided, click [here](#).

Table B. OMIM Entries for Multicentric Osteolysis Nodulosis and Arthropathy ([View All in OMIM](#))

120360	MATRIX METALLOPROTEINASE 2; MMP2
259600	MULTICENTRIC OSTEOLYSIS, NODULOSIS, AND ARTHROPATHY; MONA

Molecular Pathogenesis

MMP2 encodes metalloproteinase-2 enzyme (MMP2), a type IV collagenase protein also known as gelatinase. MMP2 consists of four functional domains: signal peptide, propeptide domain, catalytic domain, and hemopexin domain.

Pathogenic variants include deletions and missense, nonsense, and splice site variants. Most pathogenic variants are private and homozygous. Most *MMP2* pathogenic variants lead to loss of gelatinolytic activity of the enzyme MMP2 [Azzollini et al 2014].

The study of osteoblast cell lines from *Mmp2*-null mice showed that the loss of Mmp2 protein leads to decreased bone mineralization, destruction of articular cartilage, joint erosion, and defects in osteoblast and osteoclast growth [Mosig et al 2007].

Mechanism of disease causation. Loss of function

Cancer and Benign Tumors

Somatic *MMP2* pathogenic variants that result in abnormal MMP2 expression are associated with cancers (e.g., gastric, colorectal, ovarian, melanoma, breast, and lung cancers). The [COSMIC](#) (Catalogue of Somatic Mutations in Cancer) database shows 192 unique *MMP2* variants in tissues associated with cancers.

Chapter Notes

Author Notes

Dr Katta M Girisha, MD, DM is a clinical geneticist with special interest in skeletal dysplasia and genomic diagnosis of rare diseases.

Website: kmcmedicalgenetics.in

Acknowledgments

Indian Council of Medical Research – Clinical and molecular evaluation of inherited arthropathies and multiple vertebral segmentation defects (BMS 54/2/2013)

Department of Science and Technology – Application of autozygosity mapping and exome sequencing to identify genetic basis of disorders of skeletal development (SB/SO/HS/005/2014)

Revision History

- 30 March 2023 (sw) Revision: "MMP2-Related Multicentric Osteolysis, Nodulosis, and Arthropathy" added as a synonym; Nosology of Genetic Skeletal Disorders: 2023 Revision [Unger et al 2023] added to Nomenclature
- 9 September 2021 (sw) Comprehensive update posted live
- 14 July 2016 (bp) Review posted live
- 22 February 2016 (kmg) Original submission

References

Literature Cited

- Al-Mayouf SM, Majeed M, Hugosson C, Bahabri S. New form of idiopathic osteolysis: nodulosis, arthropathy and osteolysis (NAO) syndrome. *Am J Med Genet.* 2000;93:5–10. PubMed PMID: 10861675.
- Azzollini J, Rovina D, Gervasini C, Parenti I, Fratoni A, Cubellis MV, Cerri A, Pietrogrande L, Larizza L. Functional characterisation of a novel mutation affecting the catalytic domain of MMP2 in siblings with multicentric osteolysis, nodulosis and arthropathy. *J Hum Genet.* 2014;59:631–7. PubMed PMID: 25273674.
- Bader-Meunier B, Bonafé L, Fraïtag S, Breton S, Bodemer C, Baujat G. Mutation in MMP2 gene may result in scleroderma-like skin thickening. *Ann Rheum Dis.* 2016;75:e1. PubMed PMID: 26420579.
- Bhavani GS, Shah H, Shukla A, Gupta N, Gowrishankar K, Rao AP, Kabra M, Agarwal M, Ranganath P, Ekbote AV, Phadke SR, Kamath A, Dalal A, Girisha KM. Clinical and mutation profile of multicentric osteolysis nodulosis and arthropathy. *Am J Med Genet A.* 2016;170A:410–7. PubMed PMID: 26601801.
- Castberg FC, Kjaergaard S, Mosig RA, Lobl M, Martignetti C, Martignetti JA, Myrup C, Zak M. Multicentric osteolysis with nodulosis and arthropathy (MONA) with cardiac malformation, mimicking polyarticular juvenile idiopathic arthritis: case report and literature review. *Eur J Pediatr.* 2013;172:1657–63. PubMed PMID: 23900523.
- de Vos IJHM, Wong ASW, Welting TJM, Coull BJ, van Steensel MAM. Multicentric osteolytic syndromes represent a phenotypic spectrum defined by defective collagen remodeling. *Am J Med Genet A.* 2019;179:1652–64. PubMed PMID: 31218820.
- Ekbote AV, Danda S, Zankl A, Mandal K, Maguire T, Ungerer K. Patient with mutation in the matrix metalloproteinase 2 (MMP2) gene - a case report and review of the literature. *J Clin Res Pediatr Endocrinol.* 2014;6:40–6. PubMed PMID: 24637309.
- Elsebaie H, Mansour MA, Elsayed SM, Mahmoud S, El-Sobky TA. Multicentric Osteolysis, Nodulosis, and Arthropathy in two unrelated children with matrix metalloproteinase 2 variants: Genetic-skeletal correlations. *Bone Rep.* 2021;15:101106. PubMed PMID: 34307793.
- Evans BR, Mosig RA, Lobl M, Martignetti CR, Camacho C, Grum-Tokars V, Glucksman MJ, Martignetti JA. Mutation of membrane type-1 metalloproteinase, MT1-MMP, causes the multicentric osteolysis and arthritis disease Winchester syndrome. *Am J Hum Genet.* 2012;91:572–6. PubMed PMID: 22922033.
- Gok F, Crettol LM, Alanay Y, Hacıhamdioglu B, Kocaoglu M, Bonafe L, Ozen S. Clinical and radiographic findings in two brothers affected with a novel mutation in matrix metalloproteinase 2 gene. *Eur J Pediatr.* 2010;169:363–7. PubMed PMID: 19653001.
- Huang SJ, Amendola LM, Sternen DL. Variation among DNA banking consent forms: points for clinicians to bank on. *J Community Genet.* 2022;13:389–97. PubMed PMID: 35834113.
- Jeong SY, Kim BY, Kim HJ, Yang JA, Kim OH. A novel homozygous MMP2 mutation in a patient with Torg-Winchester syndrome. *J Hum Genet.* 2010;55:764–6. PubMed PMID: 20720557.

- Jónsson H, Sulem P, Kehr B, Kristmundsdóttir S, Zink F, Hjartarson E, Hardarson MT, Hjorleifsson KE, Eggertsson HP, Gudjonsson SA, Ward LD, Arnadóttir GA, Helgason EA, Helgason H, Gylfason A, Jonasdóttir A, Jonasdóttir A, Rafnar T, Frigge M, Stacey SN, Th Magnusson O, Thorsteinsdóttir U, Masson G, Kong A, Halldorsson BV, Helgason A, Gudbjartsson DF, Stefansson K. Parental influence on human germline de novo mutations in 1,548 trios from Iceland. *Nature*. 2017;549:519–22. PubMed PMID: 28959963.
- Kröger L, Löppönen T, Ala-Kokko L, Kröger H, Jauhonen HM, Lehti K, Jääskeläinen J. A novel mutation in the matrix metalloproteinase 2 coding gene associated with intrafamilial variability of multicentric osteolysis, nodulosis, and arthropathy. *Mol Genet Genomic Med*. 2019;7:e802. PubMed PMID: 31268248.
- Martignetti JA, Aqeel AA, Sewairi WA, Boumah CE, Kambouris M, Mayouf SA, Sheth KV, Eid WA, Dowling O, Harris J, Glucksman MJ, Bahabri S, Meyer BF, Desnick RJ. Mutation of the matrix metalloproteinase 2 gene (MMP2) causes a multicentric osteolysis and arthritis syndrome. *Nat Genet*. 2001;28:261–5. PubMed PMID: 11431697.
- Mosig RA, Dowling O, DiFeo A, Ramirez MC, Parker IC, Abe E, Diouri J, Aqeel AA, Wylie JD, Oblander SA, Madri J, Bianco P, Apte SS, Zaidi M, Doty SB, Majeska RJ, Schaffler MB, Martignetti JA. Loss of MMP-2 disrupts skeletal and craniofacial development and results in decreased bone mineralization, joint erosion and defects in osteoblast and osteoclast growth. *Hum Mol Genet*. 2007;16:1113–23. PubMed PMID: 17400654.
- Phadke SR, Ramirez M, Difeo A, Martignetti JA, Girisha KM. Torg-Winchester syndrome: lack of efficacy of pamidronate therapy. *Clin Dysmorphol*. 2007;16:95–100. PubMed PMID: 17351352.
- Pichler K, Karall D, Kotzot D, Steichen-Gersdorf E, Rümmele-Waibel A, Mittaz-Crettol L, Wanschitz J, Bonafé L, Maurer K, Superti-Furga A, Scholl-Bürgi S. Bisphosphonates in multicentric osteolysis, nodulosis and arthropathy (MONA) spectrum disorder - an alternative therapeutic approach. *Sci Rep*. 2016;6:34017. PubMed PMID: 27687687.
- Richards S, Aziz N, Bale S, Bick D, Das S, Gastier-Foster J, Grody WW, Hegde M, Lyon E, Spector E, Voelkerding K, Rehm HL, et al. Standards and guidelines for the interpretation of sequence variants: a joint consensus recommendation of the American College of Medical Genetics and Genomics and the Association for Molecular Pathology. *Genet Med*. 2015;17:405–24. PubMed PMID: 25741868.
- Rouzier C, Vanatka R, Bannwarth S, Philip N, Coussement A, Paquis-Flucklinger V, Lambert JC. A novel homozygous MMP2 mutation in a family with Winchester syndrome. *Clin Genet*. 2006;69:271–6. PubMed PMID: 16542393.
- Stenson PD, Mort M, Ball EV, Chapman M, Evans K, Azevedo L, Hayden M, Heywood S, Millar DS, Phillips AD, Cooper DN. The Human Gene Mutation Database (HGMD®): optimizing its use in a clinical diagnostic or research setting. *Hum Genet*. 2020;139:1197–207. PubMed PMID: 32596782.
- Temtamy SA, Ismail S, Aglan MS, Ashour AM, Hosny LA, El-Badry TH, Aboul-Ezz EH, Amr K, Fateen E, Maguire T, Ungerer K, Zankl A. A report of three patients with MMP2 associated hereditary osteolysis. *Genet Couns*. 2012;23:175–84. PubMed PMID: 22876575.
- Tuysuz B, Mosig R, Altun G, Sancak S, Glucksman MJ, Martignetti JA. A novel matrix metalloproteinase 2 (MMP2) terminal hemopexin domain mutation in a family with multicentric osteolysis with nodulosis and arthritis with cardiac defects. *Eur J Hum Genet*. 2009;17:565–72. PubMed PMID: 18985071.
- Unger S, Ferreira CR, Mortier GR, Ali H, Bertola DR, Calder A, Cohn DH, Cormier-Daire V, Girisha KM, Hall C, Krakow D, Makitie O, Mundlos S, Nishimura G, Robertson SP, Savarirayan R, Sillence D, Simon M, Sutton VR, Warman ML, Superti-Furga A. Nosology of genetic skeletal disorders: 2023 revision. *Am J Med Genet A*. 2023. Epub ahead of print.

Zankl A, Bonafé L, Calcaterra V, Di Rocco M, Superti-Furga A. Winchester syndrome caused by a homozygous mutation affecting the active site of matrix metalloproteinase 2. *Clin Genet.* 2005;67:261–6. PubMed PMID: 15691365.

Zankl A, Pachman L, Poznanski A, Bonafé L, Wang F, Shusterman Y, Fishman DA, Superti-Furga A. Torg syndrome is caused by inactivating mutations in MMP2 and is allelic to NAO and Winchester syndrome. *J Bone Miner Res.* 2007;22:329–33. PubMed PMID: 17059372.

License

GeneReviews® chapters are owned by the University of Washington. Permission is hereby granted to reproduce, distribute, and translate copies of content materials for noncommercial research purposes only, provided that (i) credit for source (<http://www.genereviews.org/>) and copyright (© 1993-2024 University of Washington) are included with each copy; (ii) a link to the original material is provided whenever the material is published elsewhere on the Web; and (iii) reproducers, distributors, and/or translators comply with the [GeneReviews® Copyright Notice and Usage Disclaimer](#). No further modifications are allowed. For clarity, excerpts of GeneReviews chapters for use in lab reports and clinic notes are a permitted use.

For more information, see the [GeneReviews® Copyright Notice and Usage Disclaimer](#).

For questions regarding permissions or whether a specified use is allowed, contact: admasst@uw.edu.